GI cancers

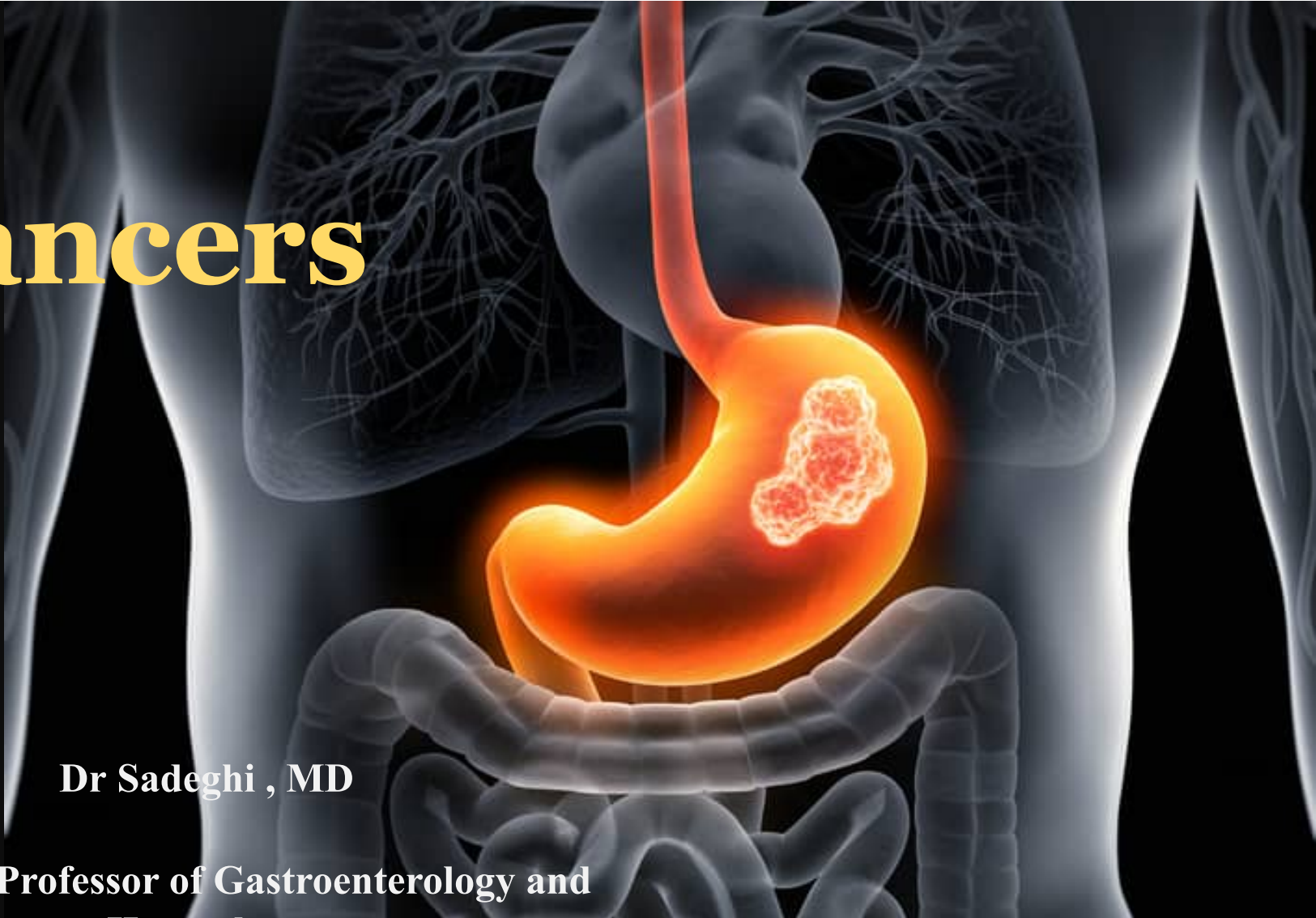

An anatomical illustration of the human digestive system, showing the esophagus, stomach, and small intestine. The stomach is highlighted in a bright orange color, and a large, irregular, reddish-orange tumor is visible on its right side. The background is dark, and the overall image has a medical, scientific feel.

Dr Sadeghi , MD

Associate Professor of Gastroenterology and



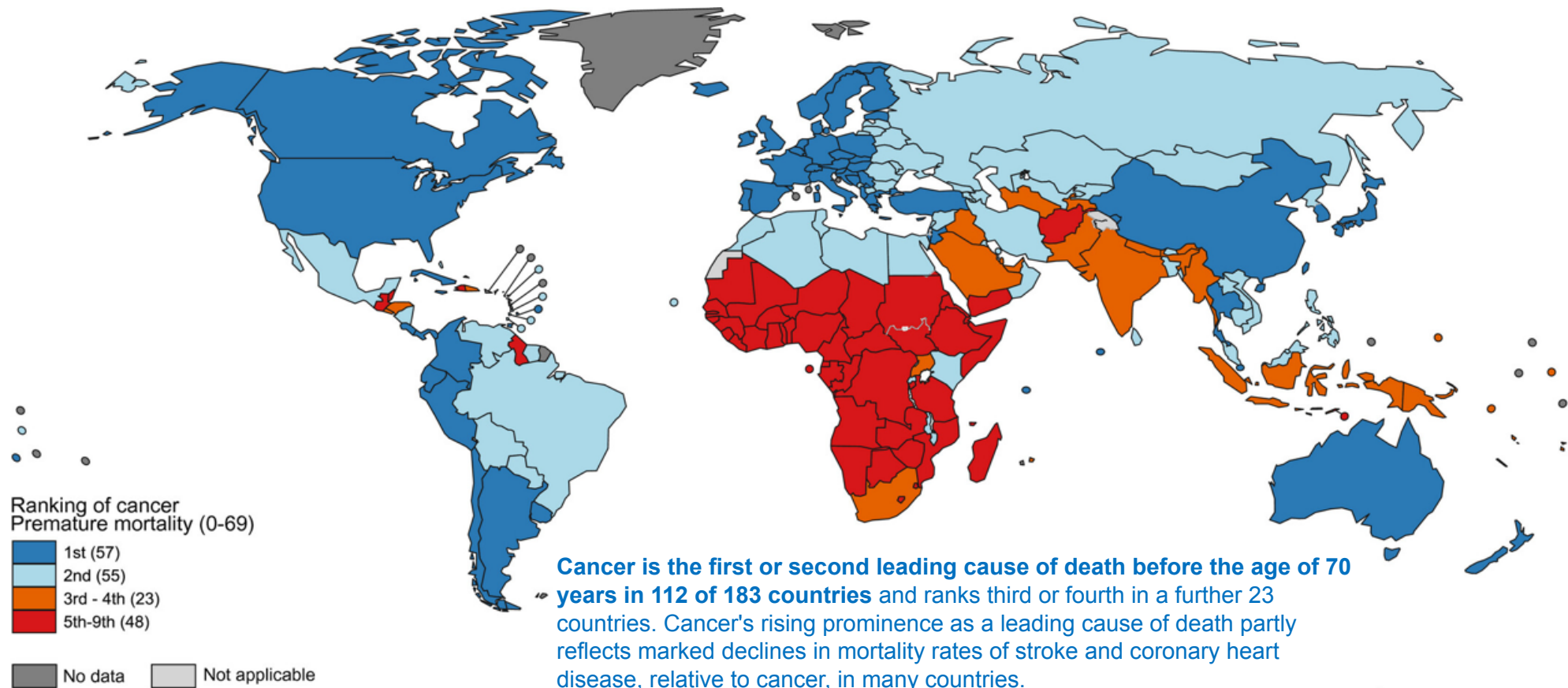

Distribution of Cases and Deaths for the Top 10 Most Common Cancers in 2020.

Both sexes



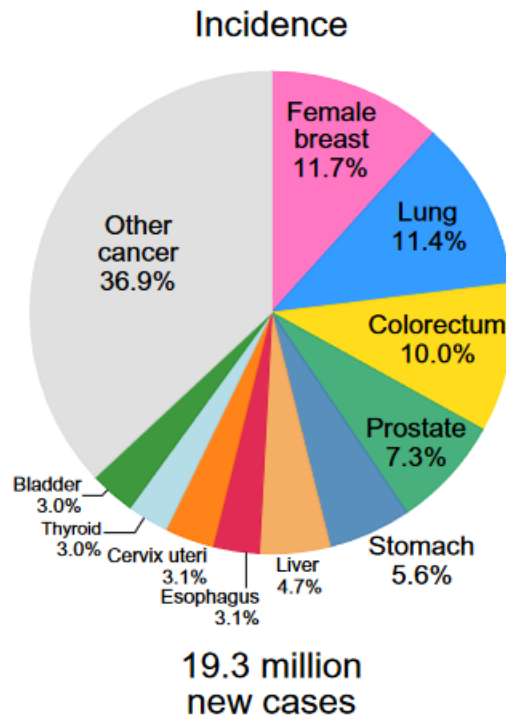

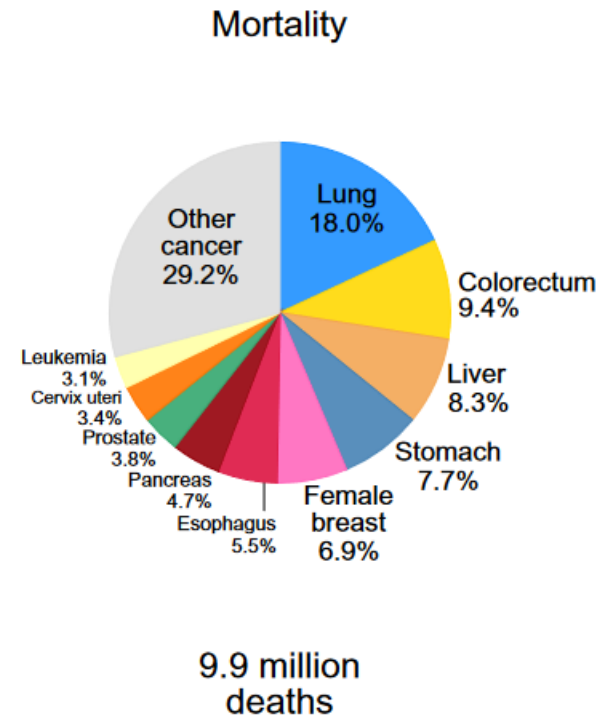

Distribution of Cases and Deaths for the Top 10 Most Common Cancers in 2020.

Males

