



Management of IDA in IBD

MIMIC IBD

Dr. Kalantari

Dr. Farahvash

Dr.Eshaghhoseini

Dr.Tabaeian

Dr.Jamali

- Colonoscopy has been done:
- - left sided ulcerative colitis
- - friability and superficial ulceration till the left colon
- - no deep ulceration
- - no skip lesions





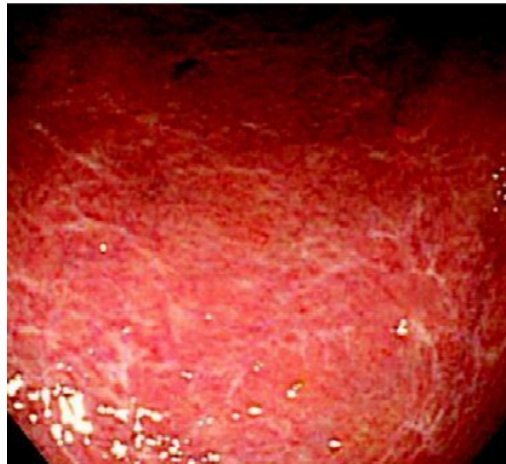

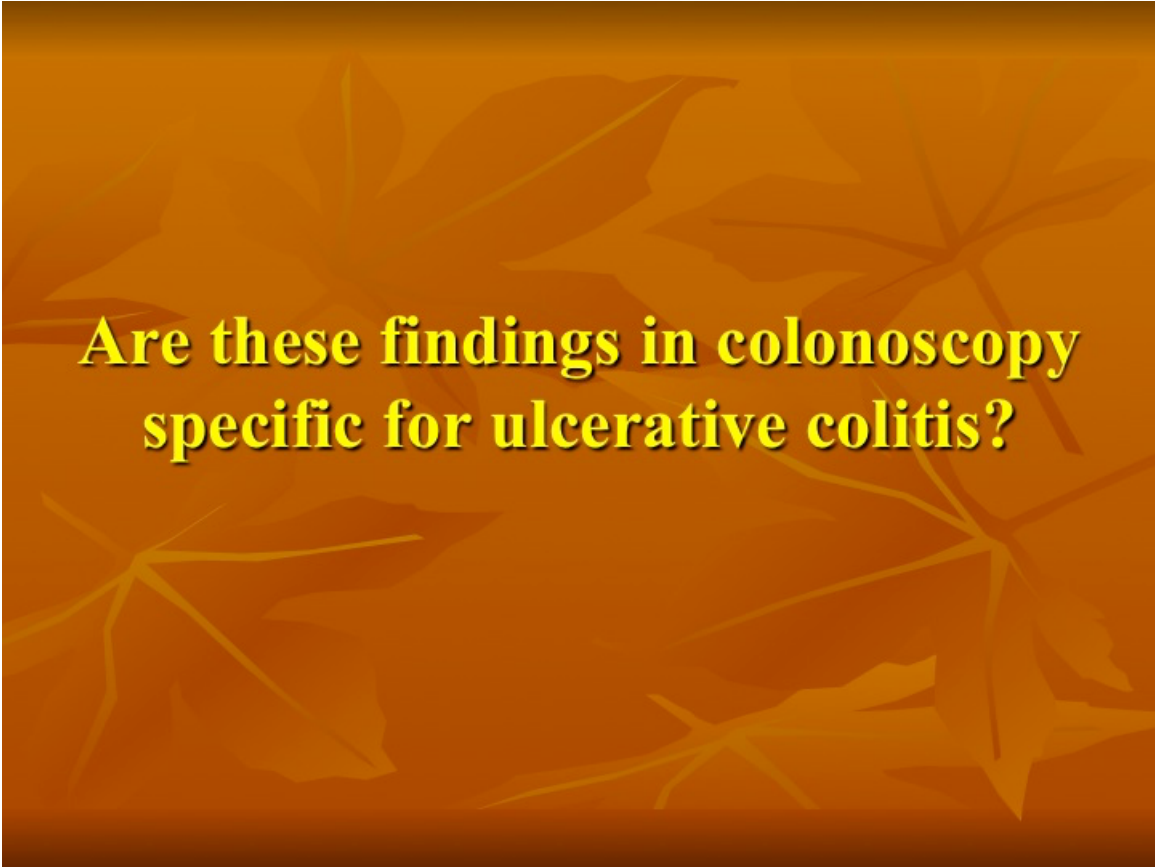

**Are these findings in colonoscopy
specific for ulcerative colitis?**

