علل مرگ ناگهانی در جوانان

Wolff-Parkinson-
White syndrome

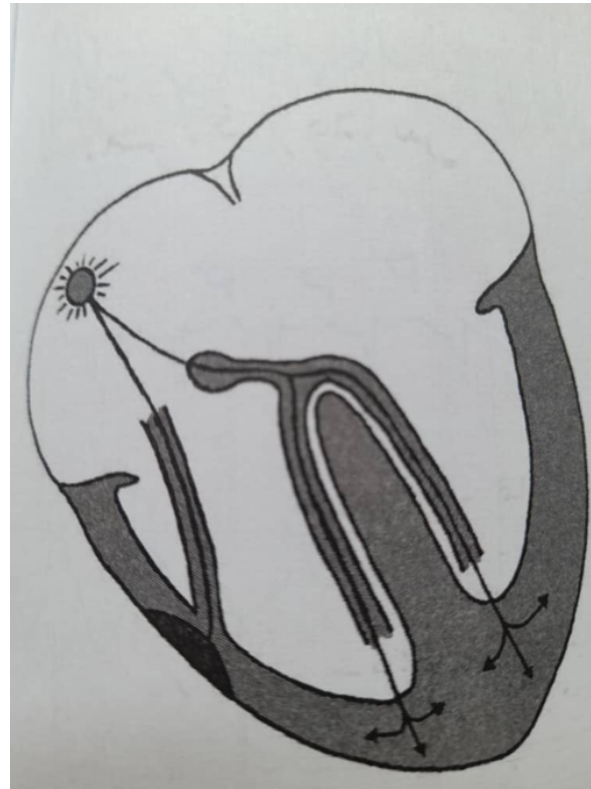

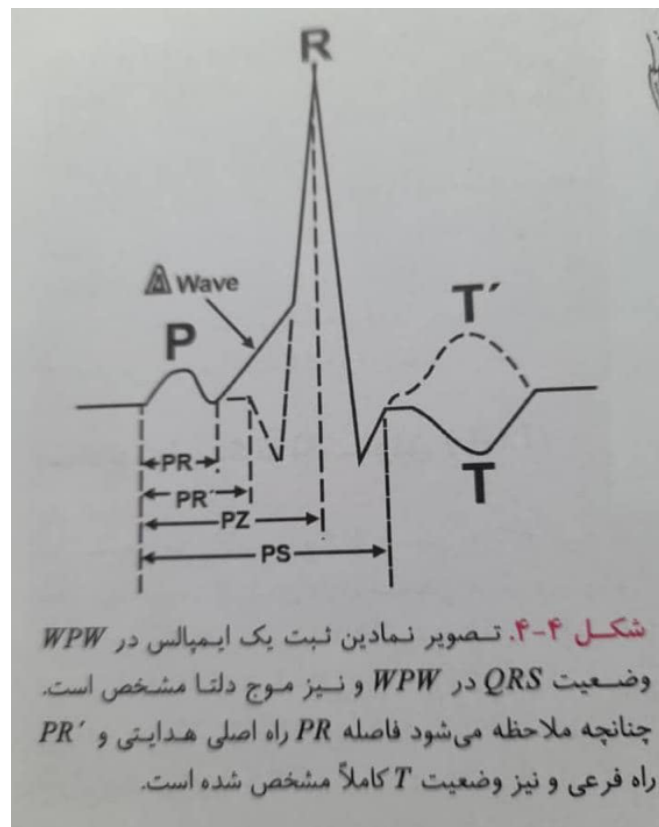

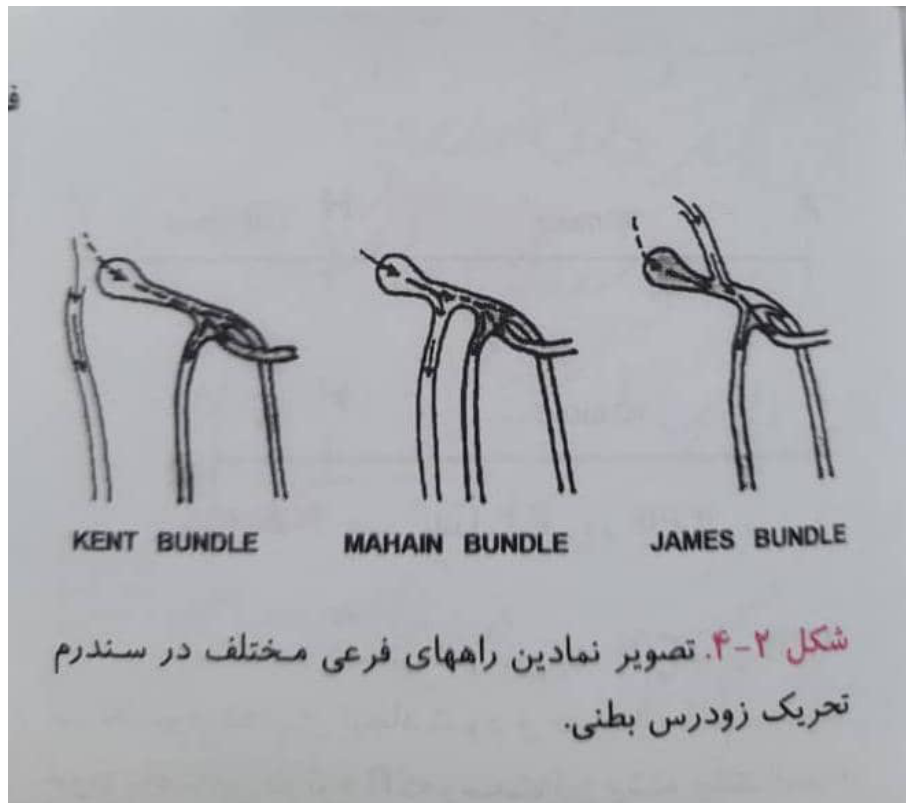

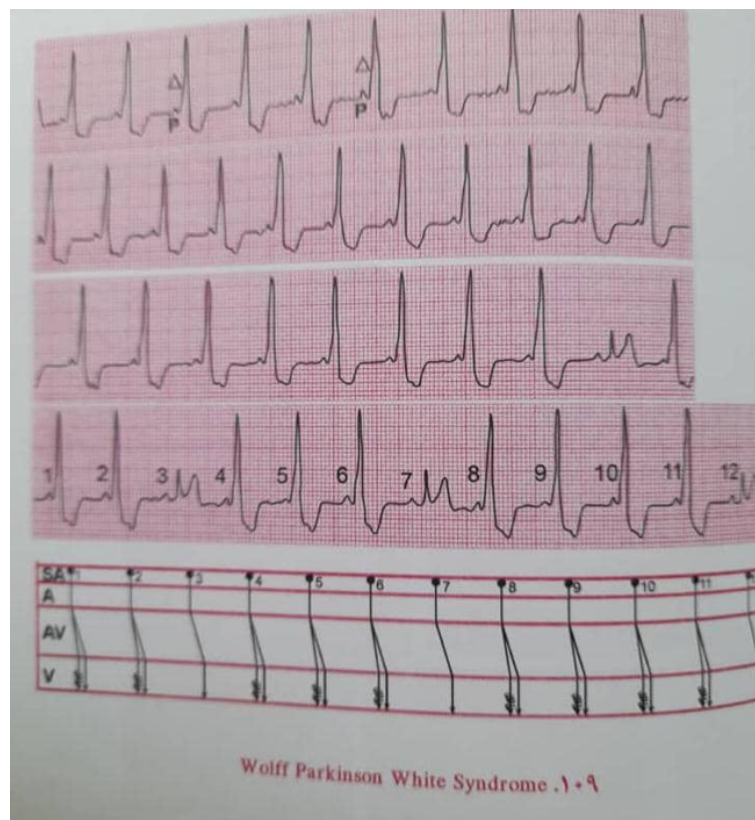

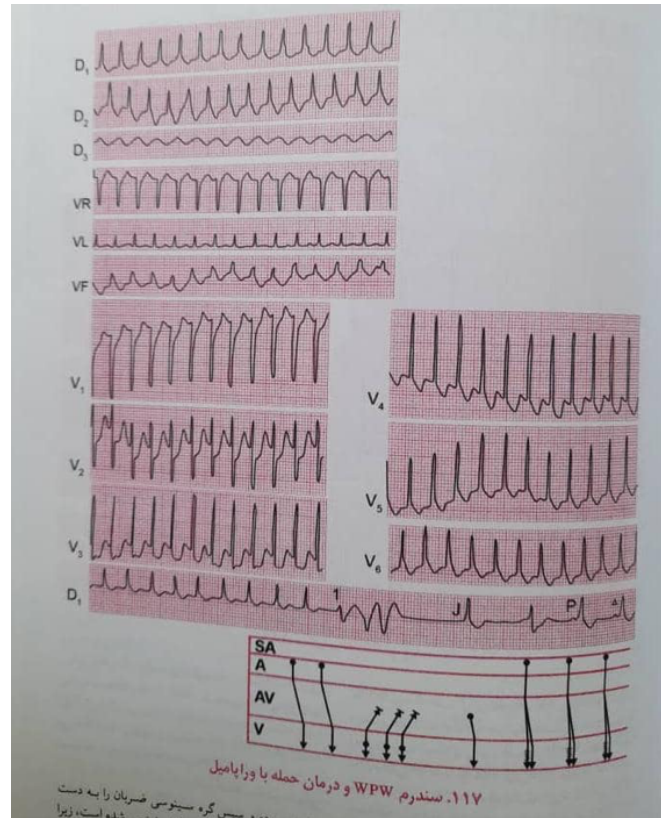

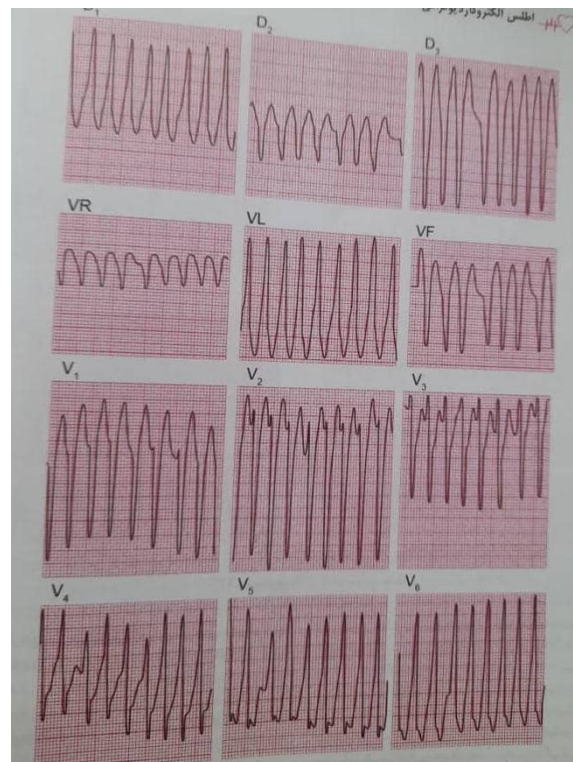

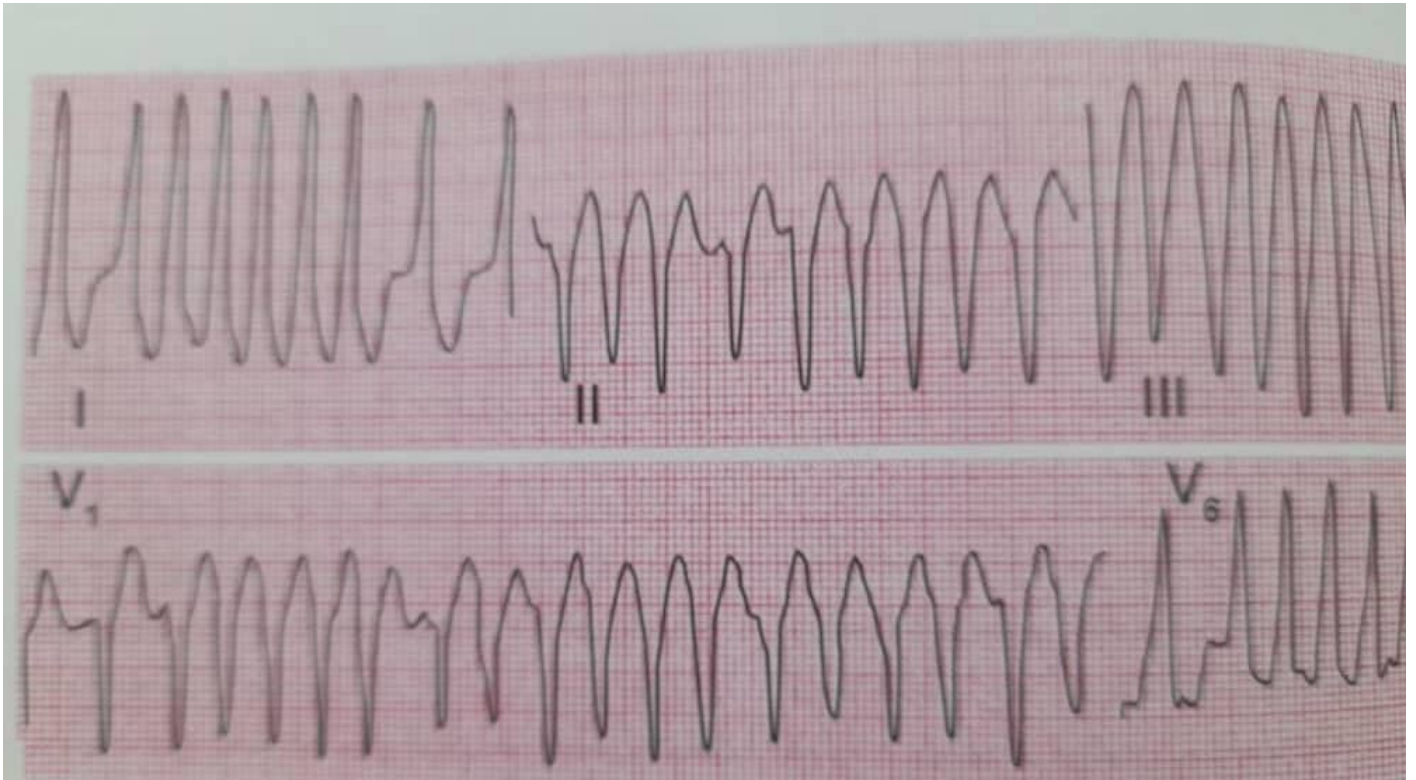

hypertrophic
cardiomyopat



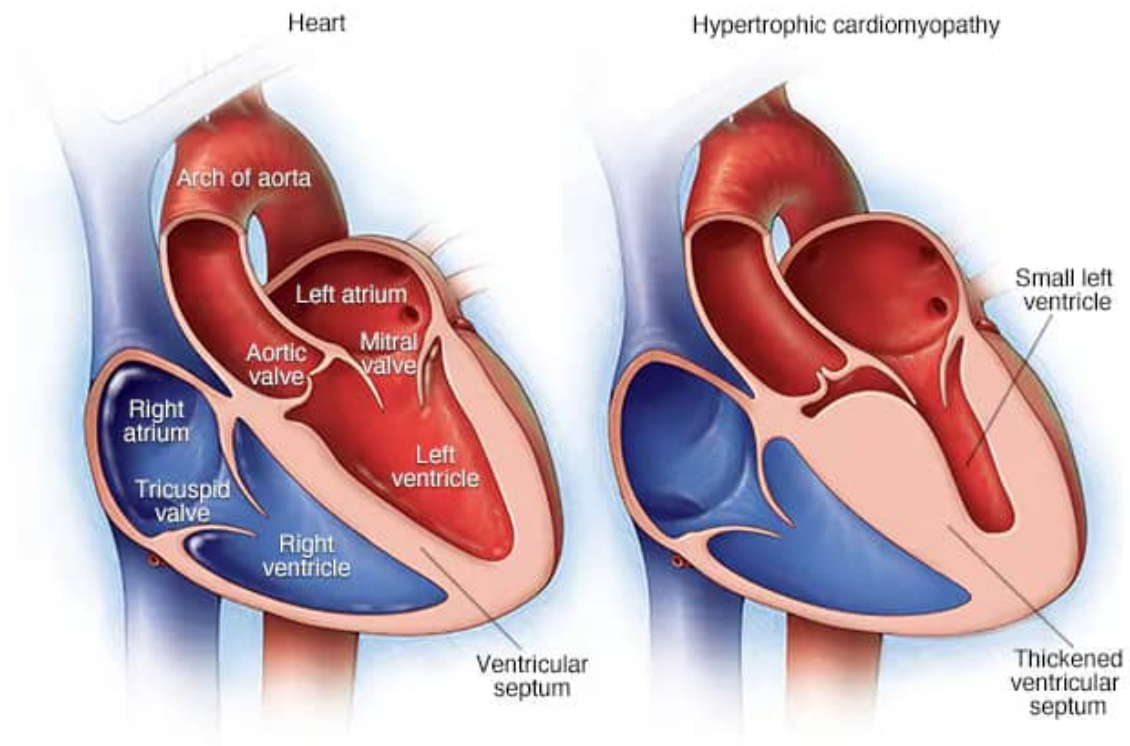

© MAYO FOUNDATION FOR MEDICAL EDUCATION AND RESEARCH. ALL RIGHTS RESERVED.



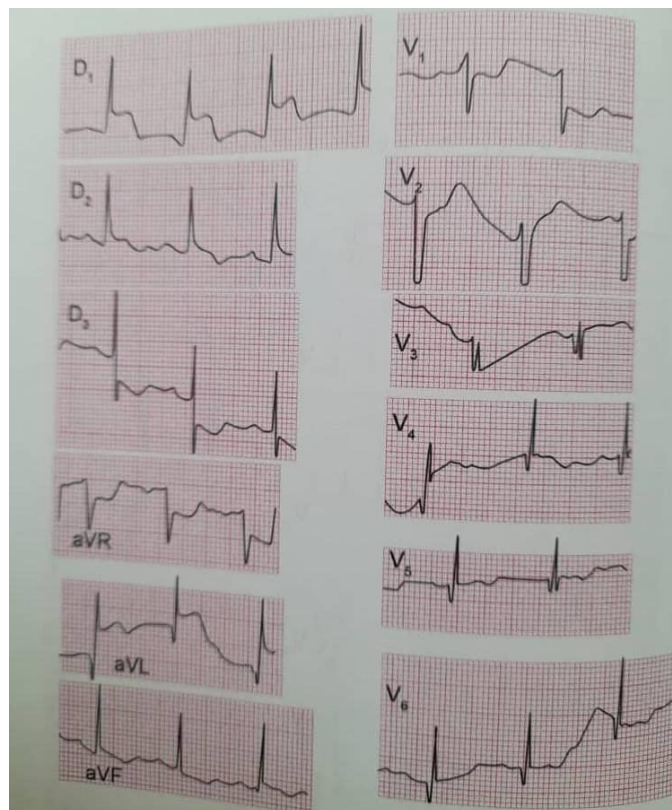

Brugada syndrome

